# **CASE REPORT**

**Open Access** 



# West-Nile virus encephalitis in an immunocompetent pediatric patient: successful recovery

Salvatore Savasta<sup>1</sup>, Francesca Rovida<sup>2</sup>, Thomas Foiadelli<sup>1,3\*</sup>, Anna Maria Campana<sup>1</sup>, Elena Percivalle<sup>2</sup>, Gian Luigi Marseglia<sup>1,3</sup> and Fausto Baldanti<sup>2,3</sup>

# Abstract

**Background:** West Nile virus (WNV) is a mosquito-borne RNA virus belonging to the *Flaviviridae* family. Symptomatic infection happens in only about 20% of the cases, while WNV neuroinvasive disease (WNND) is rare and accounts for less than 1%. There is insufficient information about natural history and clinical course in children, because underdiagnosis is common, and reports are scarce. On the other hand, Europe has seen a dramatic increase of WNV infections in the last decades, and the Po valley itself, in Northern Italy, has become an endemic region since 2013.

**Case presentation:** We hereby report a case of West-Nile virus neuroinvasive disease in a 12-year-old boy. This is one of the very few cases diagnosed in the Italian pediatric population. The clinical presentation was compatible with acute encephalitis. Diagnosis was made by detection of specific IgM in both serum and cerebrospinal fluid. He finally was discharged with complete recovery, and no neurologic sequelae after a 12-months follow up period.

**Conclusions:** Given its non-specific clinical presentation, the diffusion of WNV constitutes a crucial and emerging concern. Even though rare, neuroinvasive WNV infection should always be suspected in pediatric patients, living or traveling in endemic areas, presenting with meningitis, encephalitis or acute flaccid paralysis during the WNV transmission season.

Keywords: West Nile virus, Encephalitis, Pediatric, Flavivirus, Neuroinvasive disease, Italy

# Background

West Nile virus (WNV) is a mosquito-borne RNA virus belonging to the *Flaviviridae* family (genus *Flavivirus*) [1]. The main vector are mosquitoes belonging to the *Culex* genus which infects birds, the main WNV vertebrate hosts. WNV is maintained in nature due to mosquitoes and birds enzootic cycle, while humans and horses are accidental hosts [2]. The majority (~ 80%) of WNV infections in humans are asymptomatic. Symptomatic infections are mostly (~ 20%) associated with a mild, self-limiting febrile illness (WNF), whereas WNV neuroinvasive disease (WNND) develops in < 1% of

\* Correspondence: thomas.foiadelli@gmail.com

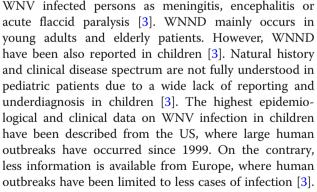

In this report, we describe a case of West-Nile virus encephalitis in a 12-years old immunocompetent child in the Lombardy Region, Northern Italy, a WNV endemic area since 2013 [4].



© The Author(s). 2018 **Open Access** This article is distributed under the terms of the Creative Commons Attribution 4.0 International License (http://creativecommons.org/licenses/by/4.0/), which permits unrestricted use, distribution, and reproduction in any medium, provided you give appropriate credit to the original author(s) and the source, provide a link to the Creative Commons license, and indicate if changes were made. The Creative Commons Public Domain Dedication waiver (http://creativecommons.org/publicdomain/zero/1.0/) applies to the data made available in this article, unless otherwise stated.

<sup>&</sup>lt;sup>1</sup>Pediatric Clinic, Fondazione IRCCS Policlinico San Matteo, V.le C. Golgi, 19 –, 27100 Pavia (PV), Italy

<sup>&</sup>lt;sup>3</sup>Department of Clinical, Surgical, Diagnostic and Pediatric Sciences, University of Pavia, Pavia, Italy

Full list of author information is available at the end of the article

## **Case presentation**

In mid September 2014, a 12-year-old boy presented at the Pediatric Emergency Department of the Fondazione IRCCS Policlinico San Matteo, Pavia, due to persistent fever, headache and diffuse pruriginous erythematous rash. The child's mother reported that a few days before the onset of symptoms he went fishing near the family country-house in the province of Pavia (Po valley - Lombardy Region). On preliminary examination, his vital signs and general medical examination were normal. A mildly altered mental status was noted. Neurologic examination was unremarkable except for photophobia, without other signs of meningitis. Biochemical tests showed hemoglobin 12.8 mg/dl, lactate dehydrogenase 251 mU/ml (reference range: 125-220 mU/ml) and C-reactive protein 0.79 mg/dl (reference range: 0.00-0.50 mg/dl). Meningoencephalitis was suspected. The patient was thus hospitalized in the Pediatric Department and empiric antiviral and antibacterial therapies with acyclovir and ceftriaxone were promptly started. Cerebrospinal fluid (CSF) analysis showed 180 cells, glucose of 63 mg/dl (reference range: 40-70 mg/dl) and protein of 63 mg/dl (reference range: 20-45 mg/dl). Bacterial blood and CSF cultures were negative. CSF was tested by real-time RT-PCR and PCR for the following neurotropic viruses: Herpes simplex, Enterovirus, Polyomavirus JC, Herpesvirus 6, WNV, Phleboviruses and Flaviviruses. Furthermore, serum and urine were analyzed with WNV real-time RT-PCR and Flavivirus RT-PCR. The molecular investigation of neurotropic virus genome was negative in all the biological samples. Phleboviruses and WNV-IgM and IgG antibodies detection was performed in both serum and CSF samples. WNV-IgM tested positive both in serum and CSF while WNV-IgG were negative: this was confirmative for an acute WNV infection. An electroencephalogram (EEG), performed within 24-h after admission, revealed encephalitic-like bilateral slow waves and brain magnetic resonance imaging (MRI) did not reveal any abnormality.

The patient's conditions remained stable and after seven days of hospitalization he was discharged with complete recovery and EEG normalization. At discharge, WNV-IgM and WNV neutralizing antibodies were positive and a WNV-IgG seroconversion was observed. The child was followed-up for 12 months, to monitor the clinical and neurological evolution and evaluate the WNV antibodies kinetics. A complete recovery with no neurological sequelae was observed. Serum WNV-IgM persistence was still evident 12 months after the onset of the disease.

## **Discussion and conclusions**

The highest number of epidemiological and clinical data on WNV infection in pediatric patients have been conducted in the US, where large human outbreaks have occurred every year, after the first identification of the virus in 1999 [3]. Several survey studies [5, 6] of WNV infection in children (< 18 years of age), conducted in US in different periods from 1999 to 2012, demonstrated that the number of WNND in pediatric patients was about 3.8-4.0% of the total cases of symptomatic WNV infections. In Europe, less information is available about the prevalence and incidence of WNV infection in the pediatric population, probably due to the lower number of WNV human cases. In Italy, the first human cases of WNV infection have been reported in 2008. In the period 2008-2015, 173 indigenous cases of human WNND were diagnosed in Italy. Median age was 73 years (range: 10-90 years) during the entire surveillance period, varying from a minimum of 67 years (range: 41-68 years) in 2010 to 77 years (range: 42-89 years) in 2013 [7]. In the Veneto Region (North-Eastern Italy), during the period 2010-2014, 88 WNV infections were identified (46 WNND and 42 WNF). Only one patient aged < 18 years was reported (1.14%), with signs and symptoms of encephalitis [3]. Until 2013, Lombardy Region (Northern Italy) was marginally involved in WNV epidemics, when an outbreak of WNV infection occurred and eighteen cases were detected [4]. In the period 2013-2017, the Molecular Virology Unit of our hospital, as a Regional Reference Laboratory for the diagnosis of emerging viruses in the Lombardy Region, identified 72 indigenous WNV cases: the only reported pediatric patient is described in the present paper. It represents one of the very rare cases of WNND diagnosed in the pediatric population in Italy. The child came to our attention in September, when WNND tend to reach a seasonal peak in Italy [7]. Some days before the onset of symptoms the boy went fishing and during this activity he was exposed to mosquito bites in an area (Pavia province - Po valley) of the Lombardy Region which was affected by WNV-positive mosquitoes as reported by the WNV Surveillance [8]. We can hypothesize that WNV was transmitted to the child through the bite of infected mosquitoes, being this the most common way of transmission as well in adults as in children [7].

WNV infections are asymptomatic or subclinical in 70% of cases. In the pediatric population, symptomatic diseases presents mainly as WNF, while WNND occur in approximately 1% of all infections, presenting as meningitis, encephalitis or acute flaccid paralysis [2]. Compared with adults, clinical presentation of WNND in children is generally milder and followed by complete recovery (even if cases of permanent disability and deaths have been reported) [3]. Encephalitis has been more frequently reported in older age groups whereas meningitis is more commonly described in pediatric patients [9]. Moreover, detection of rash is unusual in patients with encephalitis [3], even though it has been reported as a prognostic indicator of severe disease and death [10]. The clinical presentation of our patient was compatible with encephalitis. Fortunately, the occurrence of a diffuse rash in our patient did not correlate with a negative outcome, as he was discharged with complete recovery after seven days of hospitalization.

In 2008, the European Union (EU) established the clinical and diagnostic criteria for probable and confirmed WNV case definition (European Centre for Disease Prevention and Control [ECDC]). A case is considered probable if the patient meets any of the following clinical criteria: suggestive clinical presentation (encephalitis, meningitis, fever) in the presence of WNV-specific immunoglobulin M (IgM) or IgG in serum with IgG seroconversion, or a four-fold increase in IgG titer on two subsequent samples. A confirmed case is defined as meeting the previous clinical criteria and one or more of the following additional criteria: (1) Isolation of WNV from blood or cerebrospinal fluid, (2) detection of WNV RNA in blood and/or CSF, (3) WNV-specific IgM in CSF, and (4) detection of WNV IgM at a high titer and detection of WNV IgG, confirmed by a neutralization assay. According to the EU criteria, our patient could be considered a confirmed case of WNND due to the detection of WNV IgM in CSF, collected in the symptomatic phase of the neurological infection and the subsequent WNV IgG seroconversion and positivity of WNV neutralizing antibodies.

As recommended by the CDC (Center of Disease Control and prevention), WNV therapy is mainly supportive because of the lack of a specific antiviral therapy [3]. Specifically, the patient's treatment included infusion of fluid, antipyretic, antibiotic and antiviral drugs. Remarkably, our patient successfully recovered after the acute phase and did not present any neurological sequelae during the follow-up.

In conclusion, WNV is responsible of an increasing number of neuro-invasive infections all over the world. Given its non-specific clinical presentation, the diffusion of WNV constitutes a crucial and emerging concern. Our case underlines that, even though WNND is rare, WNV-infection should be always suspected in pediatric patients, living or traveling in endemic areas, presenting with meningitis, encephalitis or acute flaccid paralysis during the WNV transmission season. Nevertheless, more detailed analysis and reports of WNND pediatric cases are needed to clarify clinical aspects and increase knowledge and awareness over this emergent disease among physicians.

#### Abbreviations

CDC: Center of Disease Control And Prevention; CSF: Cerebrospinal Fluid; EEG: Electroencephalogram; WNF: West Nile Febrile Illness; WNND: West Nile Virus Neuroinvasive Disease; WNV: West Nile Virus

#### Acknowledgements

We thank all the technical staff for handling the specimens and performing the assays.

#### Availability data and materials

Data sharing does not apply to this article as no datasets were generated or analysed during the current study. Prospective samples (serum, CSF, and urine) were collected by clinicians and handled by Molecular Virology Unit personnel; data were analyzed anonymously according to a Regional Surveillance and Preparedness Plan (DGR 12591, December 27, 2012).

#### Funding

This study was supported by funds from Lombardy Region and grant from the Ministero della Salute, Ricerca Corrente Fondazione IRCCS Policlinico San Matteo, grant no. 80206 to Dr. Elena Percivalle.

#### Authors' contributions

SS performed diagnosis, clinical follow up, therapeutic management, critical revision of the manuscript for intellectual content. FR and FB designed the manuscript and added critical revision for intellectual content. TF and AMC performed clinical assessment, data collection and interpretation, manuscript design. FR and EP performed virological investigations and laboratory data collection. GLM participated to clinical assessment and therapeutic management and critically revised the paper for intellectual content. All authors have read and approved the final manuscript.

#### Ethics approval and consent to participate

The local Ethics Committee consent was not required because according to a Regional Surveillance and Preparedness Plan (DGR 12591, December 27, 2012), diagnostic detection of WNV infections in the Lombardy Region was centralized at the Regional Reference Laboratory (Molecular Virology Unit, Fondazione IRCCS Policlinico San Matteo, Pavia).

#### Consent for publication

Patients with suspected WNV infections are automatically included in a Regional diagnostic protocol. The patient's parents signed an informed consent upon admission to the University Hospital.

#### **Competing interests**

The authors declare that they have no competing interests.

#### **Publisher's Note**

Springer Nature remains neutral with regard to jurisdictional claims in published maps and institutional affiliations.

#### Author details

<sup>1</sup>Pediatric Clinic, Fondazione IRCCS Policlinico San Matteo, V.le C. Golgi, 19 –, 27100 Pavia (PV), Italy. <sup>2</sup>Molecular Virology Unit, Microbiology and Virology Department, Fondazione IRCCS Policlinico San Matteo, 27100 Pavia, Italy. <sup>3</sup>Department of Clinical, Surgical, Diagnostic and Pediatric Sciences, University of Pavia, Pavia, Italy.

#### Received: 22 October 2018 Accepted: 25 October 2018 Published online: 20 November 2018

#### References

- Rizzoli A, Jimenez-Clavero MA, Barzon L, et al. The challenge of West Nile virus in Europe: knowledge gaps and research priorities. Euro Surveill. 2015; 20(20):pii: 21135.
- Rizzo C, Esposito S, Azzari C, et al. West Nile virus infections in children. Pediatr Infect Dis J. 2011;30(1):65–6. https://doi.org/10.1097/INF. 0b013e31820591dc.
- Barzon L, Pacenti M, Sinigaglia A, et al. West Nile virus infection in children. Expert Rev Anti-Infect Ther. 2015;13(11):1373–86. https://doi.org/10.1586/ 14787210.2015.1083859.
- Rovida F, Sarasini A, Campanini G, et al. West Nile virus outbreak in the Lombardy region, northern Italy, summer 2013. Vector Borne Zoonotic Dis. 2015;15(4):278–83. https://doi.org/10.1089/vbz.2014.1711.
- Murray KO, Ruktanonchai D, Hesalroad D, et al. West Nile virus, Texas, USA, 2012. Emerg Infect Dis. 2013;19(11):1836–8. https://doi.org/10.3201/eid1911. 130768.
- Gaensbauer JT, Lindsey NP, Messacar K, et al. Neuroinvasive arboviral disease in the United States. 2003 to 2012. Pediatrics. 2014;134(3):e642–50. https://doi.org/10.1542/peds.2014-0498.

- Rizzo C, Napoli C, Venturi G, et al. West Nile virus transmission: results from the integrated surveillance system in Italy, 2008 to 2015. Euro Surveill. 2016; 21(37):30340. https://doi.org/10.2807/1560-7917.ES.2016.21.37.30340.
- Chiari M, Prosperi A, Faccin F, et al. West Nile virus surveillance in the Lombardy region. Northern Italy Transbound Emerg Dis. 2015;62(4):343–9. https://doi.org/10.1111/tbed.12375.
- Lindsey NP, Hayes EB, Staples JE, et al. West Nile virus disease in children, United States, 19997-2007. Pediatrics. 2009;123(6):e1084–9. https://doi.org/ 10.1542/peds.2008-3278.
- 10. Huhn GD, Dworkin MS. Rash as a prognostic factor in West Nile virus disease. Clin Infect Dis. 2006;43(3):388–9.

#### Ready to submit your research? Choose BMC and benefit from:

- fast, convenient online submission
- thorough peer review by experienced researchers in your field
- rapid publication on acceptance
- support for research data, including large and complex data types
- gold Open Access which fosters wider collaboration and increased citations
- maximum visibility for your research: over 100M website views per year

#### At BMC, research is always in progress.

Learn more biomedcentral.com/submissions

