

CORRECTION

Open Access



# Correction to: A case report of Phelan-McDermid syndrome: preliminary results of the treatment with growth hormone therapy

Rui Jin Xie<sup>1</sup>, Tian Xiao Li<sup>1</sup>, Chenyu Sun<sup>2</sup>, Ce Cheng<sup>3</sup>, Jinlin Zhao<sup>1</sup>, Hua Xu<sup>1</sup> and Yueying Liu<sup>1\*</sup>

**Correction to: Ital J Pediatr 47, 49 (2021)**  
<https://doi.org/10.1186/s13052-021-01003-w>

Figure 1 was replaced with a more appropriate image due to privacy issues in the original article [1]. All authors agreed to this correction.

#### Author details

<sup>1</sup>Affiliated Hospital of Jiangnan University, No. 1000, Hefeng Avenue, Wuxi 214122, People's Republic of China. <sup>2</sup>AMITA Health Saint Joseph Hospital Chicago, 2900 N. Lake Shore Drive, Chicago, IL 60657, USA. <sup>3</sup>The University of Arizona College of Medicine at South Campus, 2800 E. Ajo Way, Tucson, AZ 85718, USA.

Published online: 14 April 2021

#### Reference

1. Xie RJ, Li TX, Sun C, Cheng C, Zhao J, Xu H, et al. A case report of Phelan-McDermid syndrome: preliminary results of the treatment with growth hormone therapy. *Ital J Pediatr.* 2021;47(1):49. <https://doi.org/10.1186/s13052-021-01003-w>.

The original article can be found online at <https://doi.org/10.1186/s13052-021-01003-w>.

\* Correspondence: [shadow7671@163.com](mailto:shadow7671@163.com)

<sup>1</sup>Affiliated Hospital of Jiangnan University, No. 1000, Hefeng Avenue, Wuxi 214122, People's Republic of China

Full list of author information is available at the end of the article



© The Author(s). 2021 **Open Access** This article is licensed under a Creative Commons Attribution 4.0 International License, which permits use, sharing, adaptation, distribution and reproduction in any medium or format, as long as you give appropriate credit to the original author(s) and the source, provide a link to the Creative Commons licence, and indicate if changes were made. The images or other third party material in this article are included in the article's Creative Commons licence, unless indicated otherwise in a credit line to the material. If material is not included in the article's Creative Commons licence and your intended use is not permitted by statutory regulation or exceeds the permitted use, you will need to obtain permission directly from the copyright holder. To view a copy of this licence, visit <http://creativecommons.org/licenses/by/4.0/>. The Creative Commons Public Domain Dedication waiver (<http://creativecommons.org/publicdomain/zero/1.0/>) applies to the data made available in this article, unless otherwise stated in a credit line to the data.



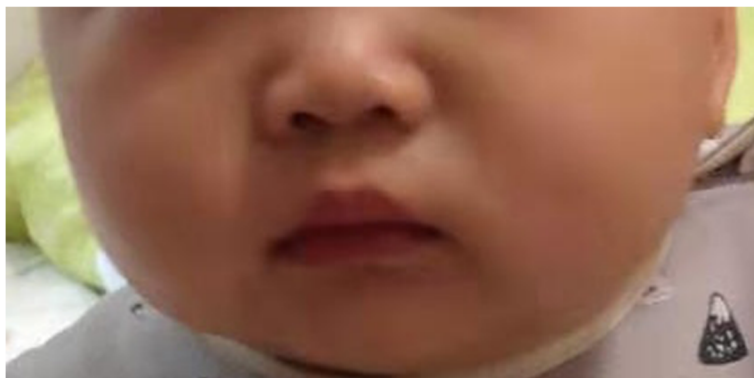

**Fig. 1** Photograph of patient: rounded face